



NTP
National Toxicology Program

Non-Neoplastic Renal Lesions of F344 Rats Exposed to β -Myrcene

Mark F. Cesta, DVM, DACVP

National Institute of Environmental Health Sciences

NTP Board of Scientific Counselors
Technical Reports Review Subcommittee Meeting

February 25, 2009





Non-neoplastic renal lesions of F344 rats exposed to β -myrcene

90-Day Study

- Tubular Necrosis
- Nephrosis
- Chronic Progressive Nephropathy (CPN)
- Hyaline Droplet Accumulation (HDA)

2-Year Study

- Nephrosis
- Chronic Progressive Nephropathy (CPN)
- Linear Papillary Mineralization







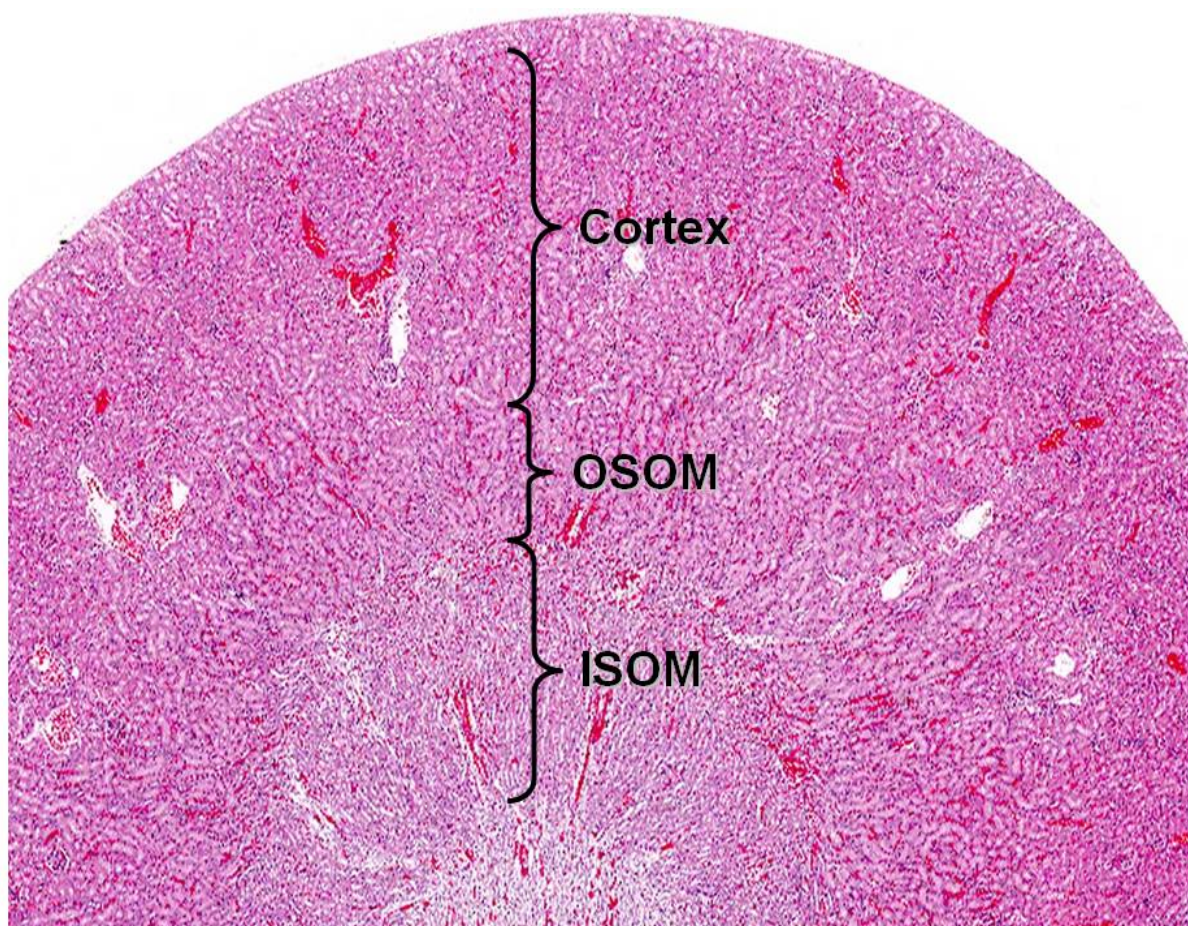

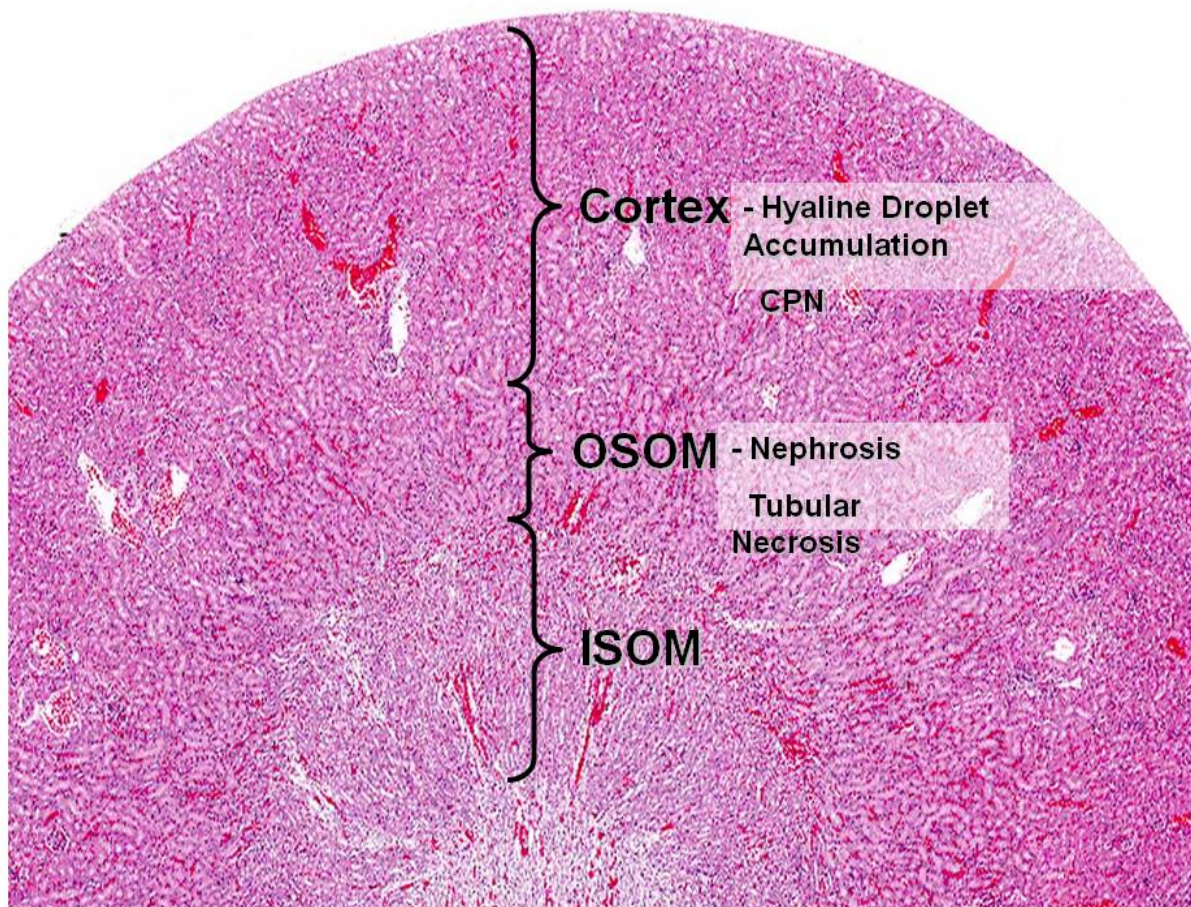

Tubular Necrosis

- 90-Day
- Males and Females
- OSOM
- Minimal to moderate severity that increased with dose

OSOM: Tubular Necrosis

90 Day Study

4 g/kg Female



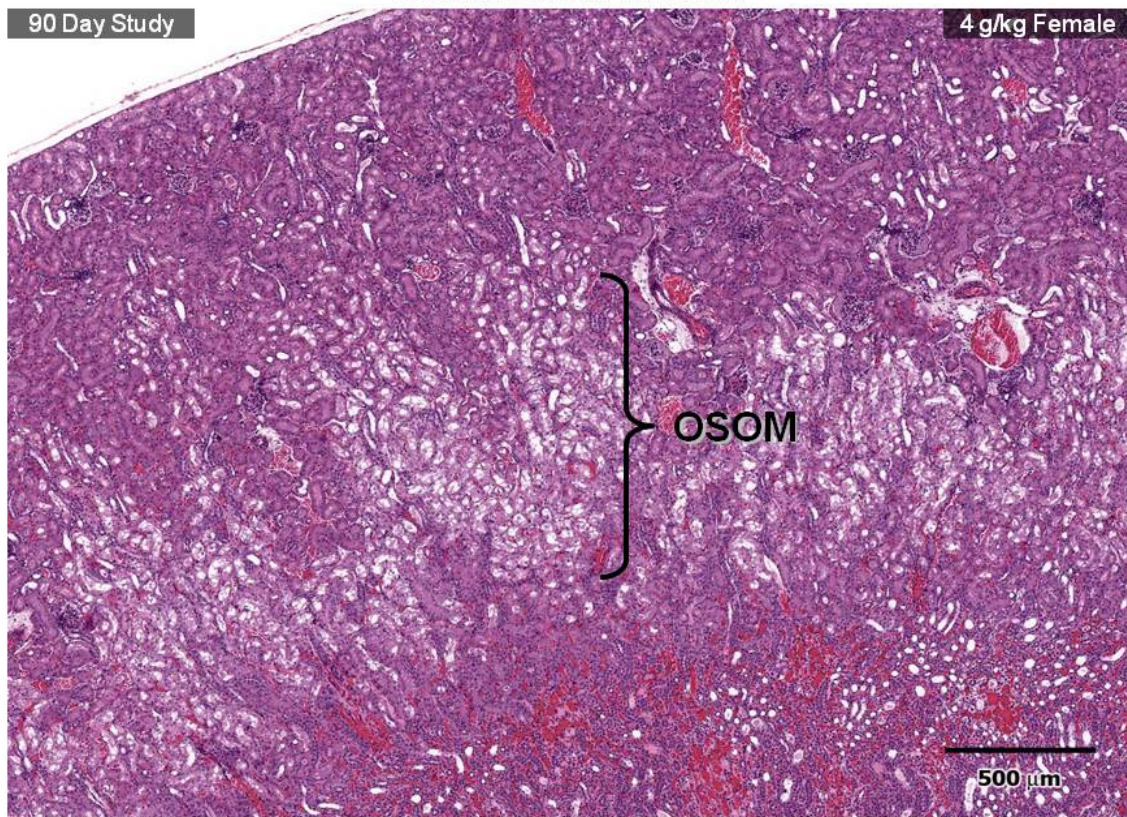

OSOM: Tubular Necrosis

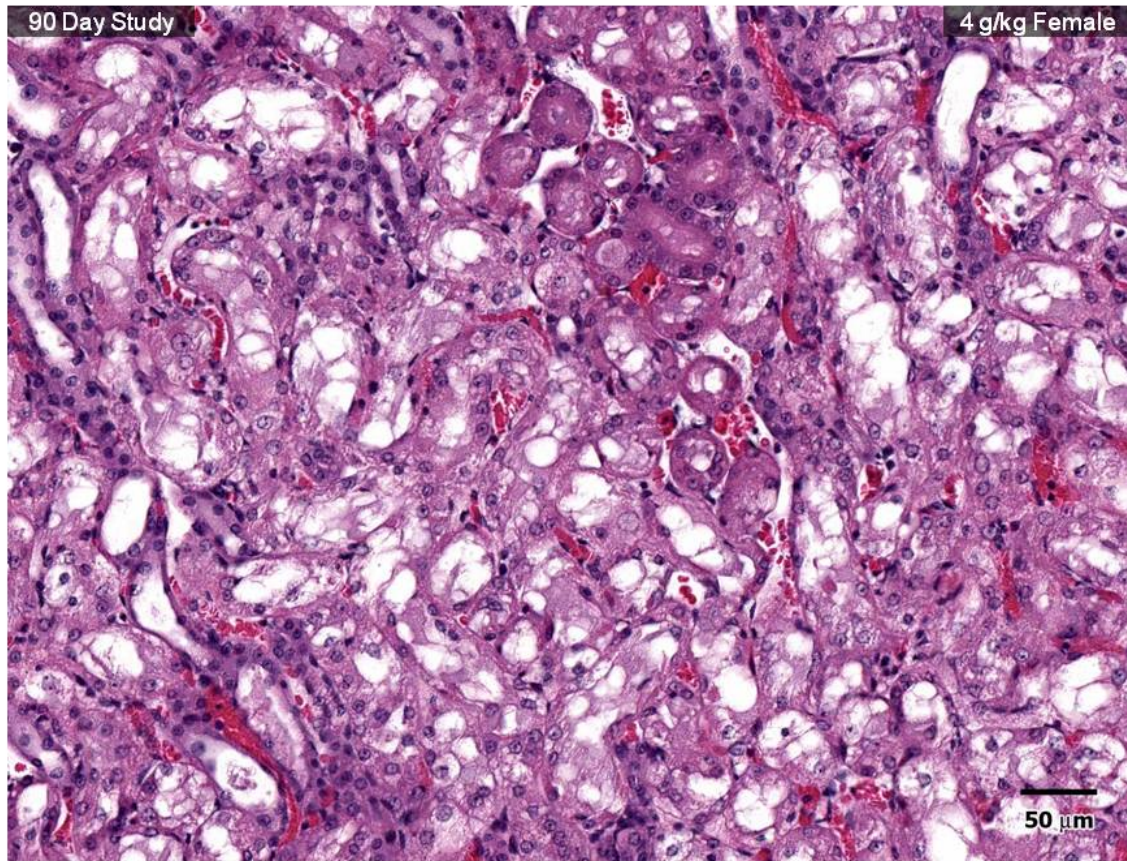

Nephrosis

- Not seen before in NTP studies
- Males > Females
- OSOM
- Severity increased with exposure duration/dose
- Lesions
 - Tubular dilation
 - Karyomegaly
 - Tubular hyperplasia
 - Tubular atrophy
 - Interstitial fibrosis
 - Collecting duct hyperplasia

OSOM: Tubule Dilation



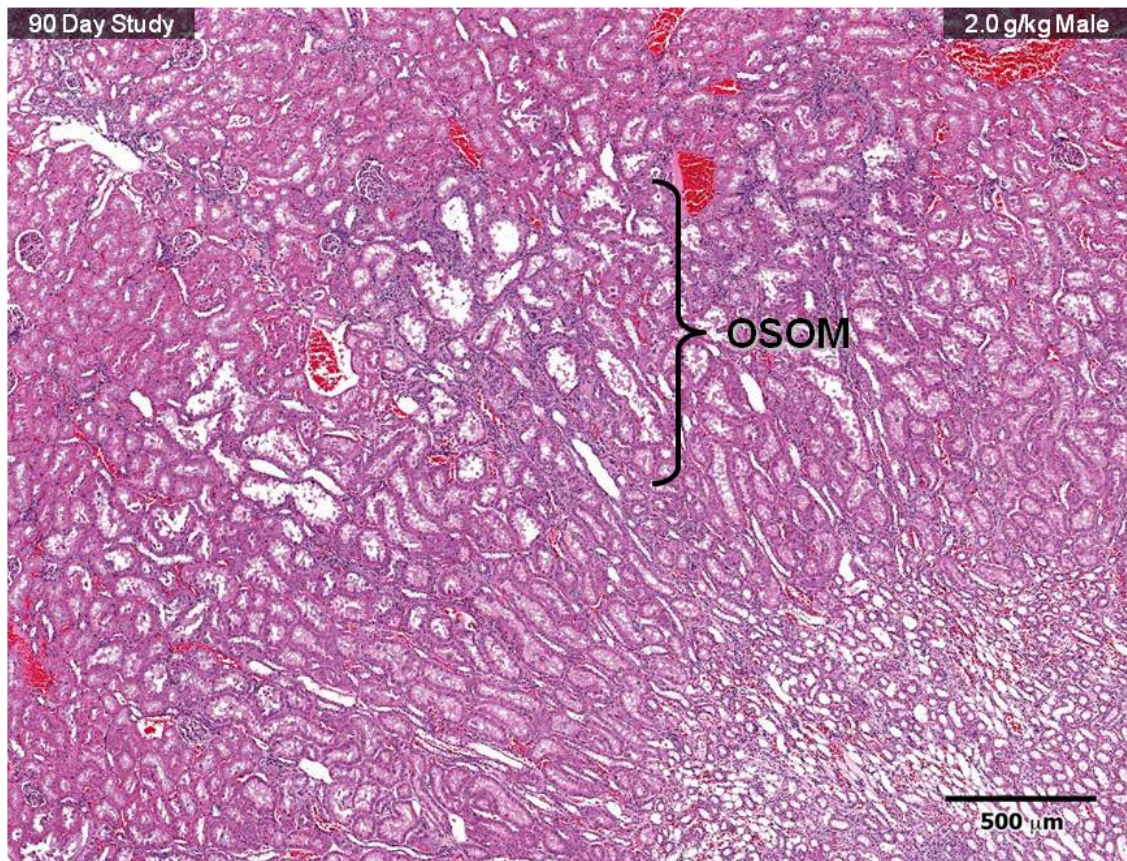

OSOM: Tubule Dilation, Karyomegaly, Single Cell Necrosis



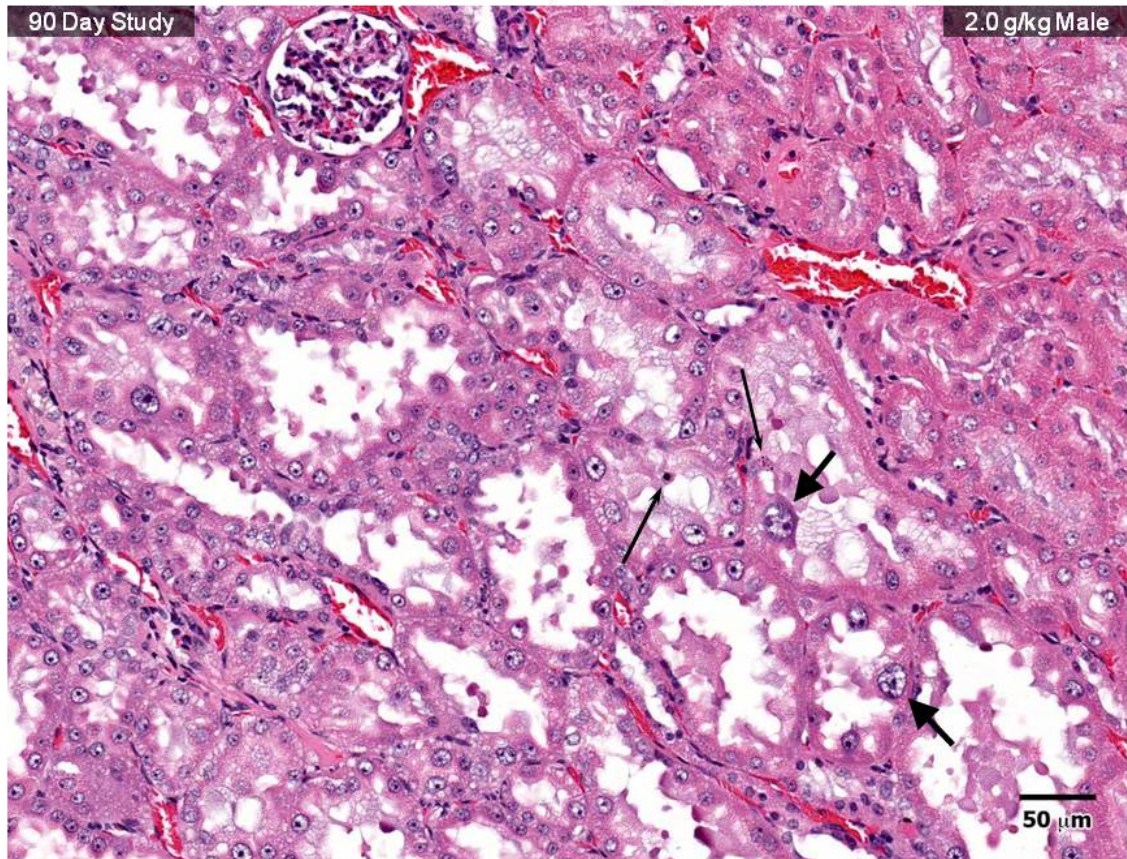

Severe Nephrosis

2 Year Study

1 g/kg Male



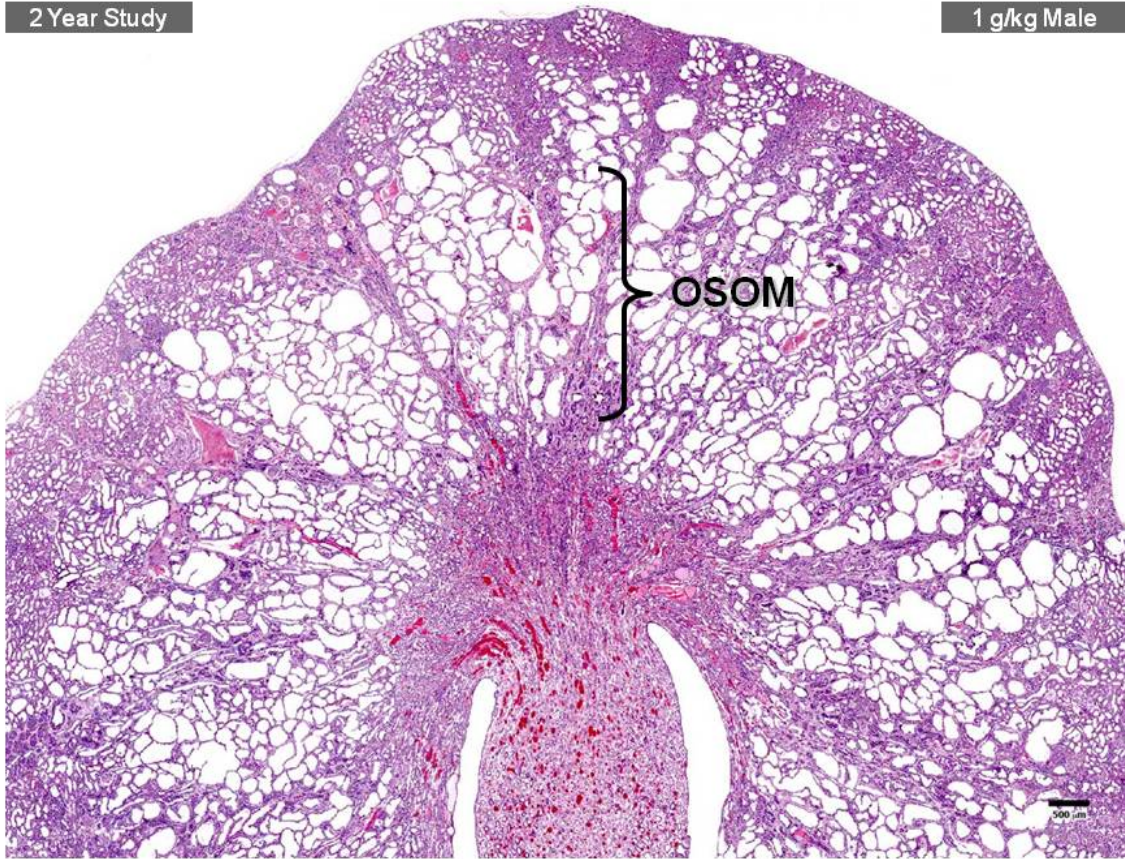

OSOM: Tubular Dilation and Karyomegaly



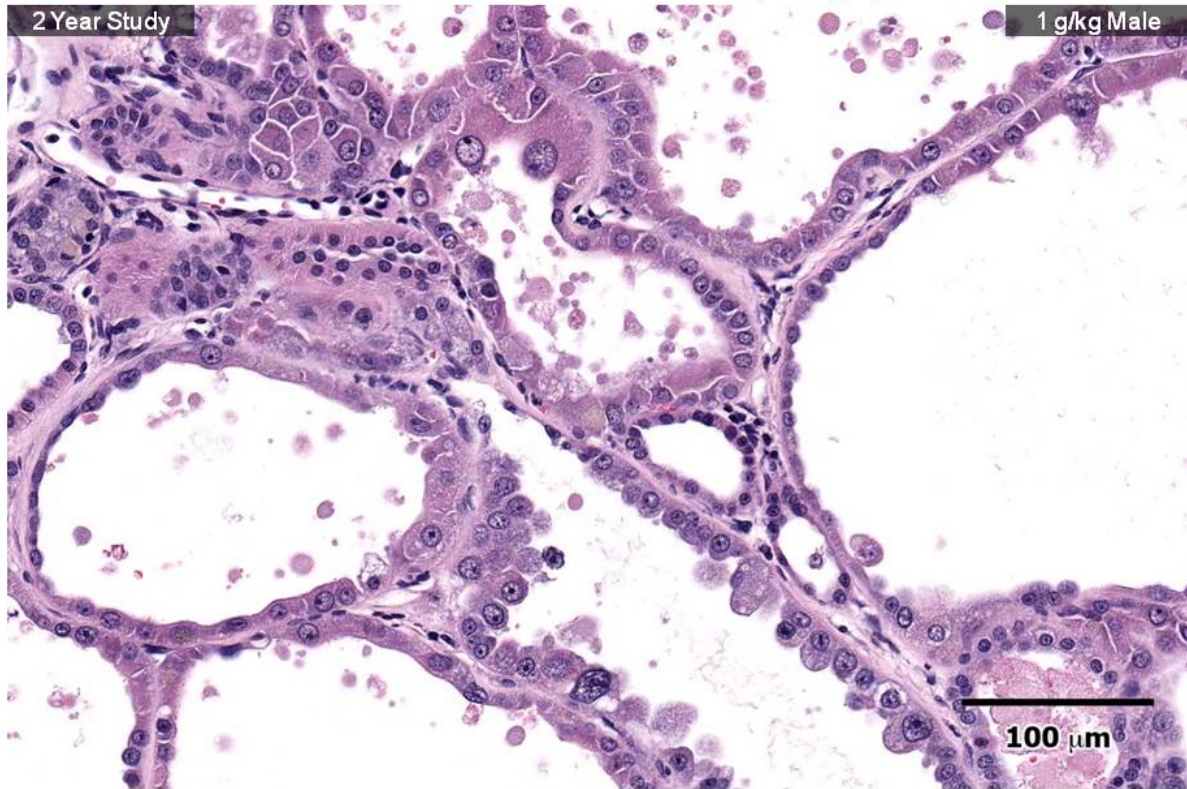

Nephrosis-Associated Tubule Hyperplasia

2 Year Study

1 g/kg Male



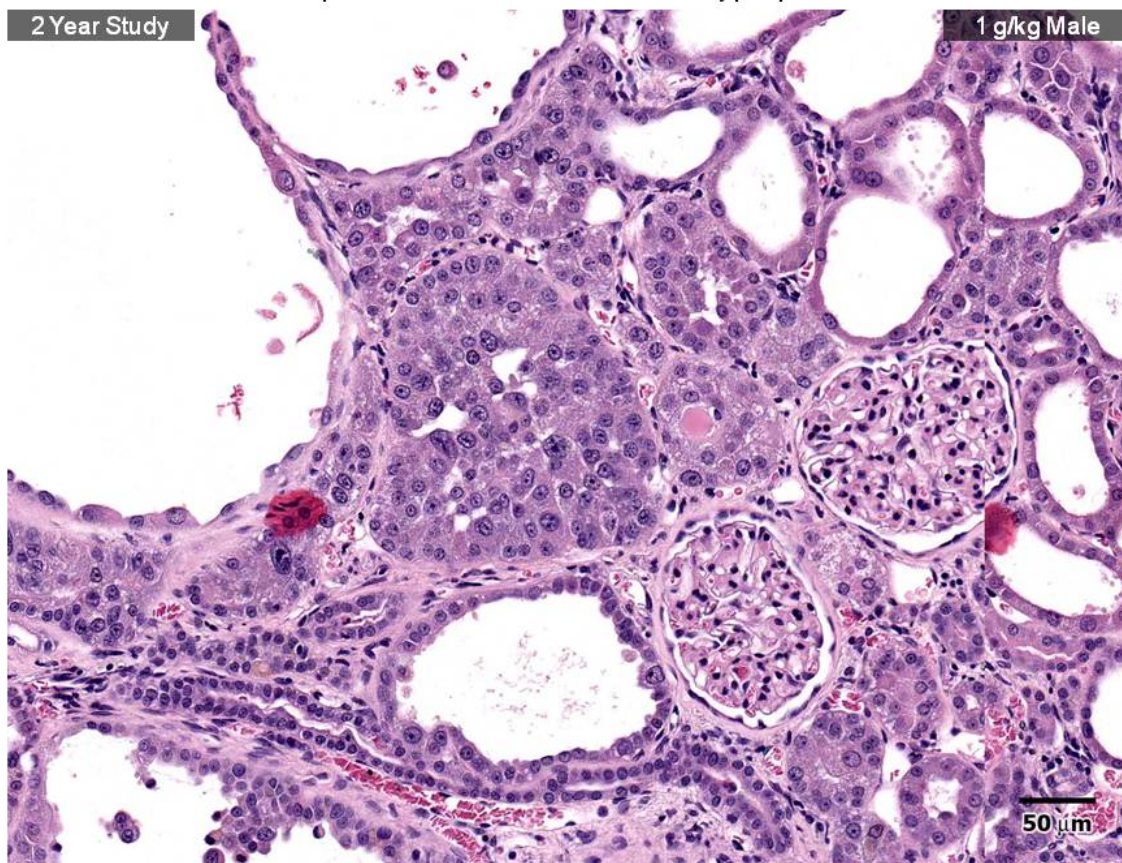

Collecting Duct Hyperplasia

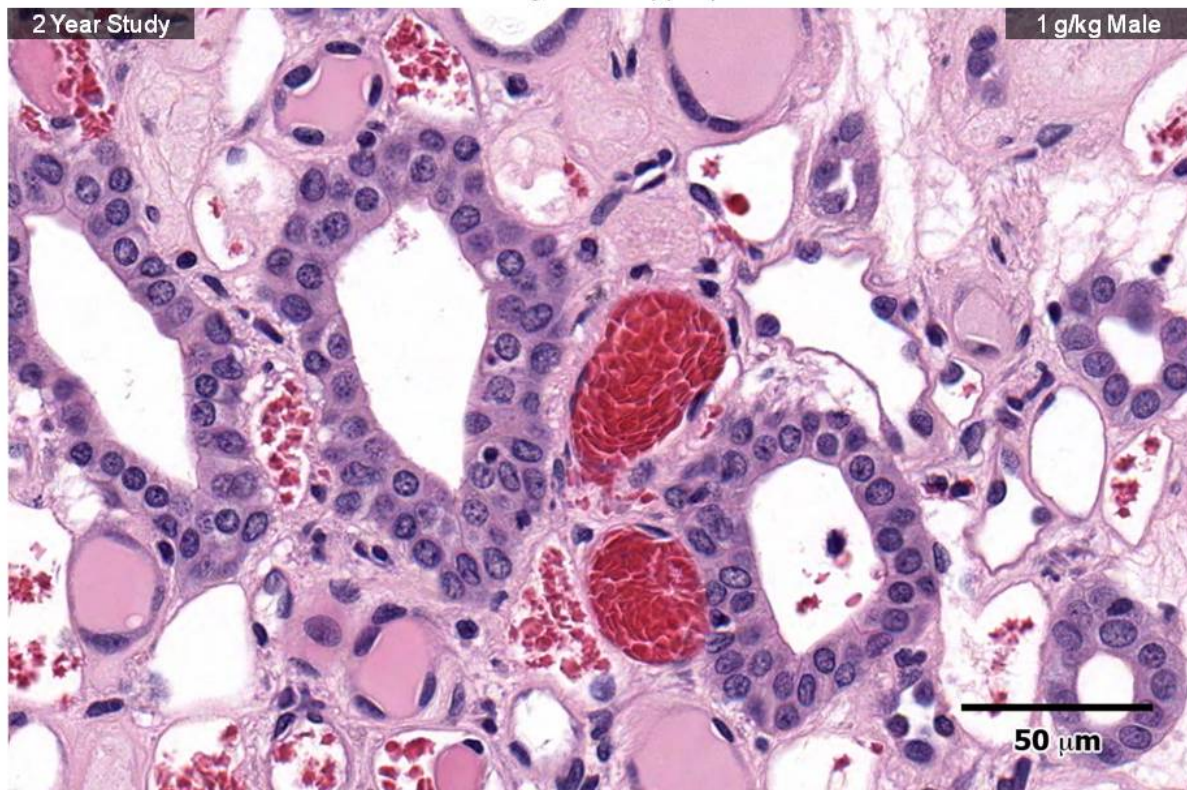



Chronic Progressive Nephropathy (CPN)

- Common spontaneous lesion - may be exacerbated by chemical exposure
- Males > Females
- Cortex
- Severity increases with age
- Lesions
 - Regenerative renal tubules (cellular basophilia, nuclear crowding)
 - Basement membrane thickening
 - Tubular hyperplasia, atrophy, dilation
 - Hyaline (protein) casts
 - Interstitial fibrosis and chronic inflammation

Mild CPN



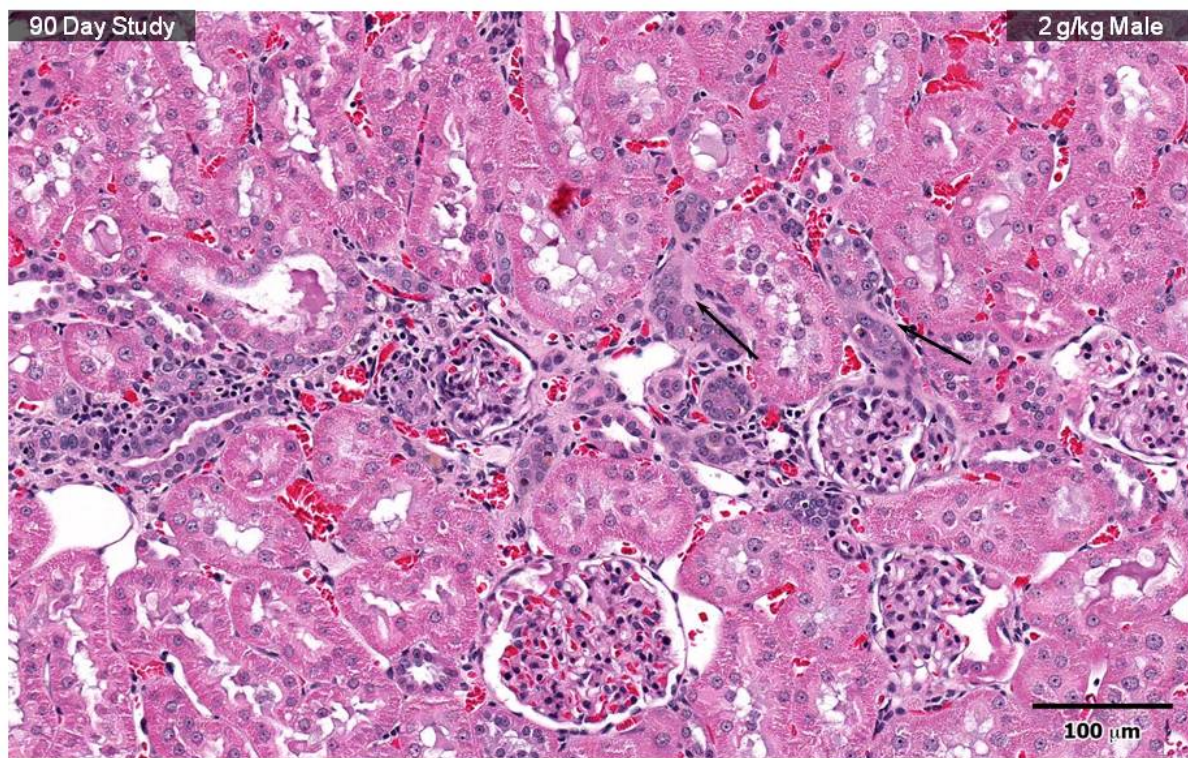

Severe CPN



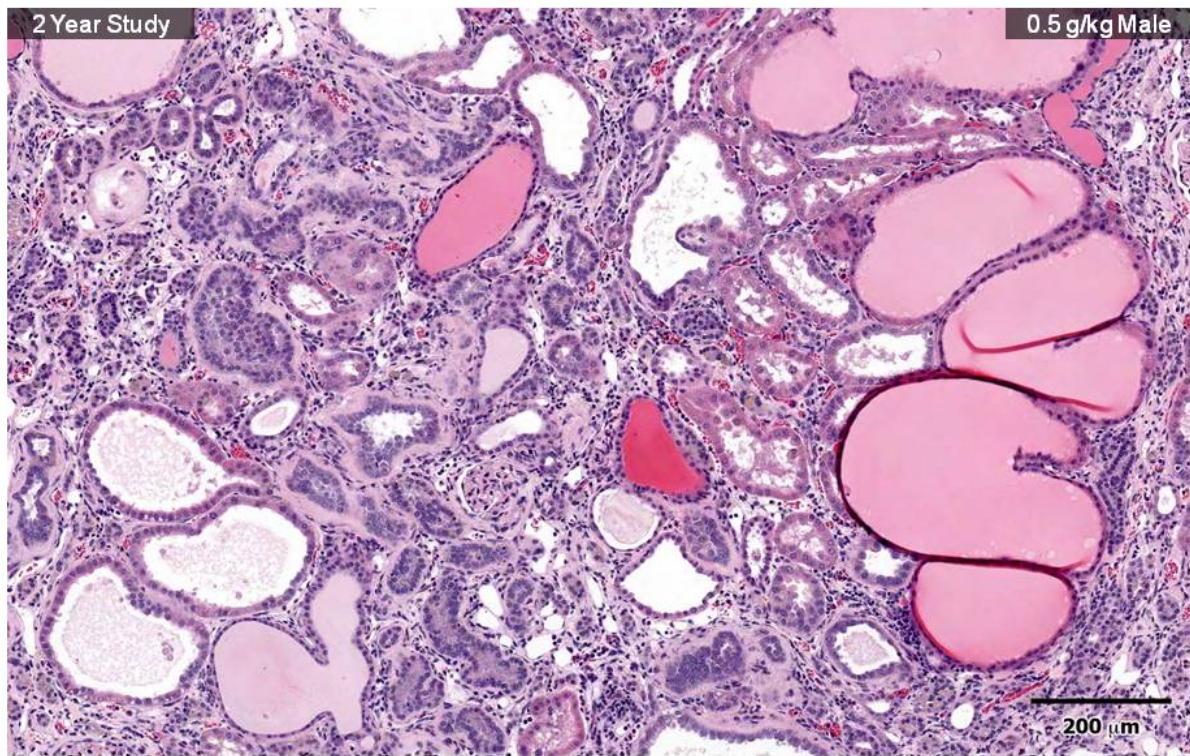

Nephrosis and CPN

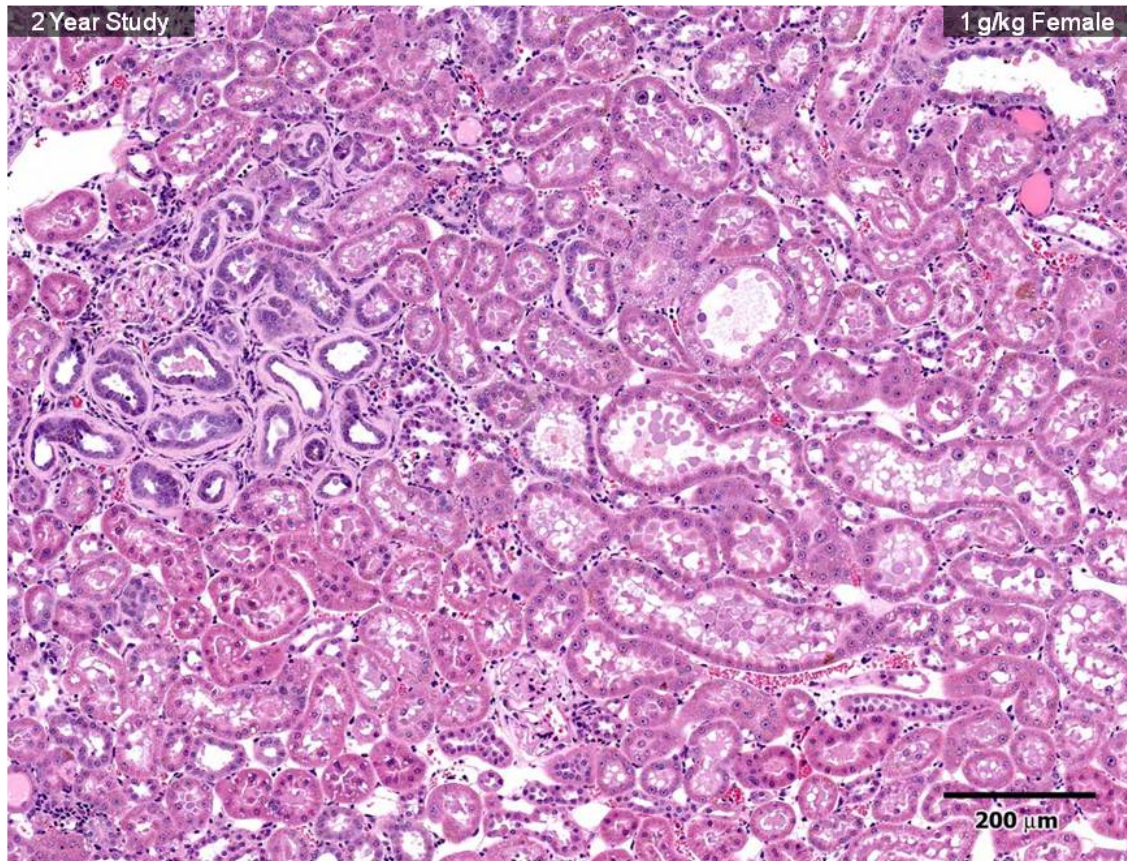



Evidence of α 2u-Globulin Nephropathy

- Male rats only
- Cortex
- Severity decreases with increased exposure duration
- Lesions:
 - Hyaline droplet accumulation (90-day)
 - Change in pattern of hyaline droplets
 - Granular casts in medulla
 - Papillary mineralization - linear pattern (2-year)

Control Hyaline Droplet Pattern



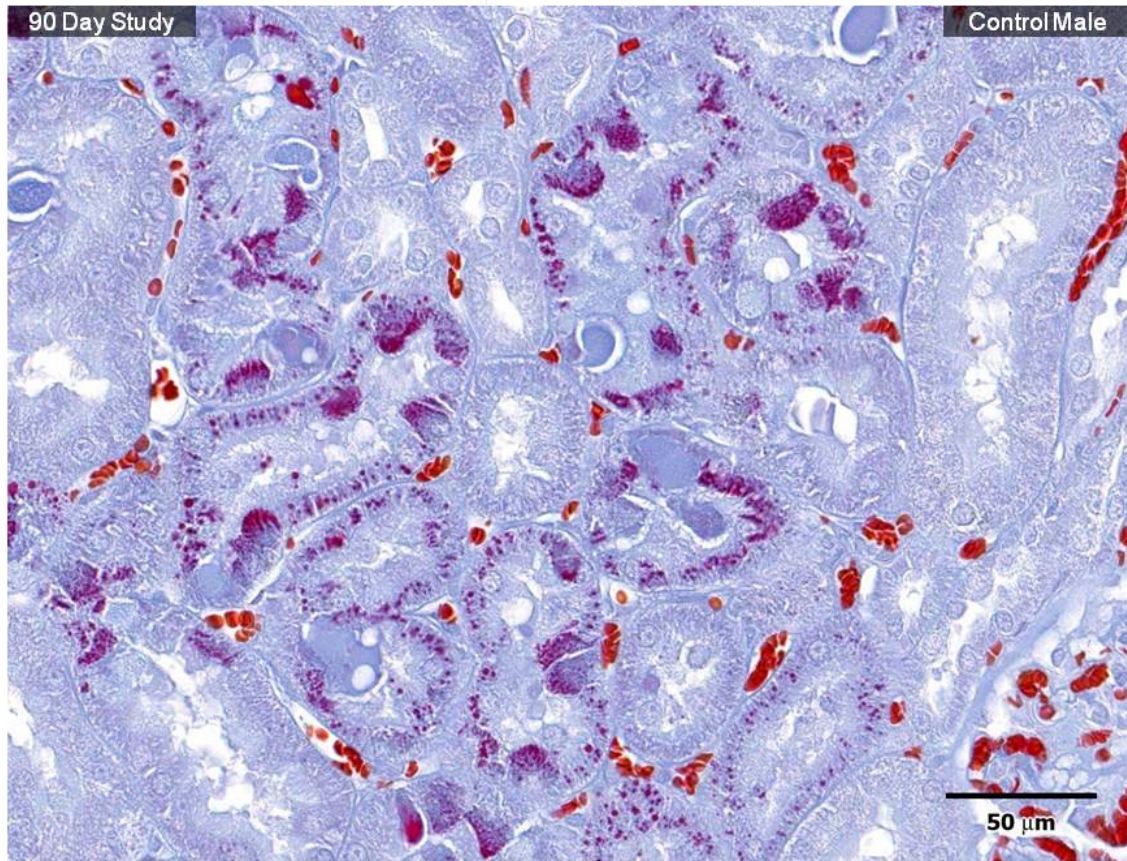

Disrupted Droplet Pattern: Crystalline Droplets, Fewer Apical Accumulations



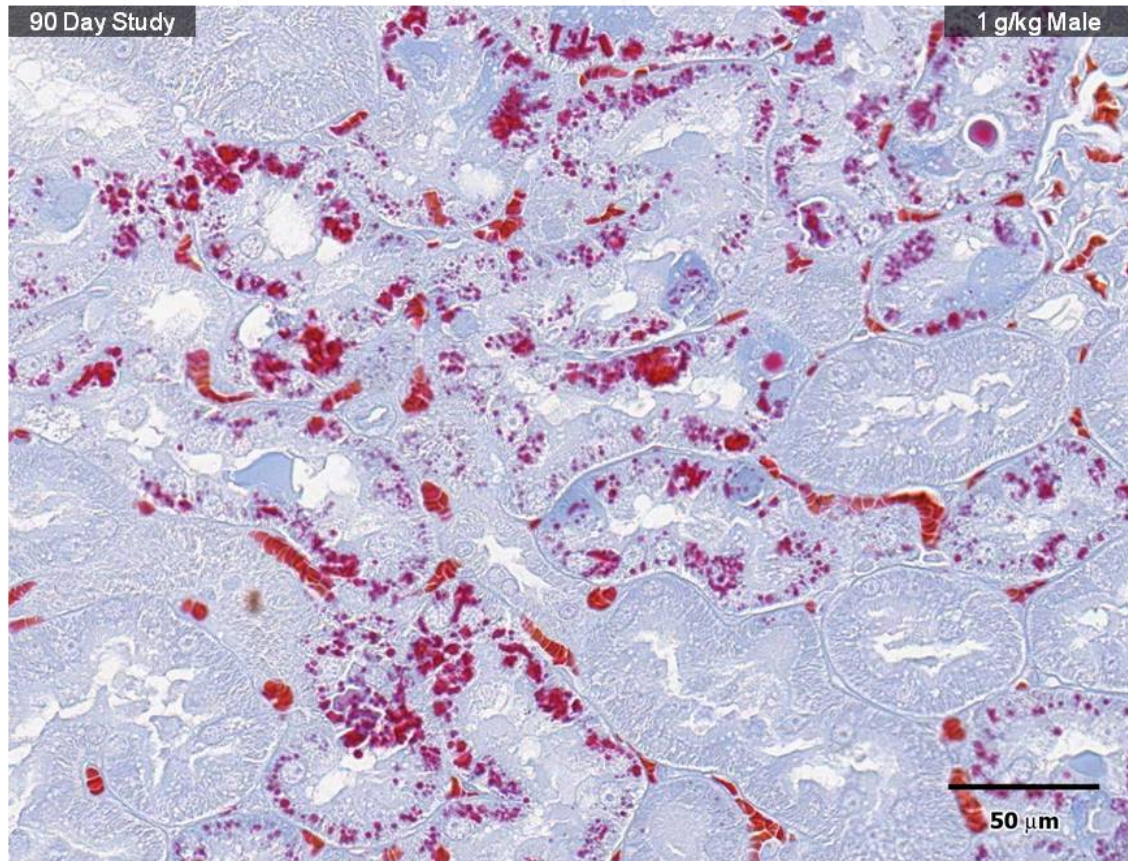

Absence of Hyaline Droplets



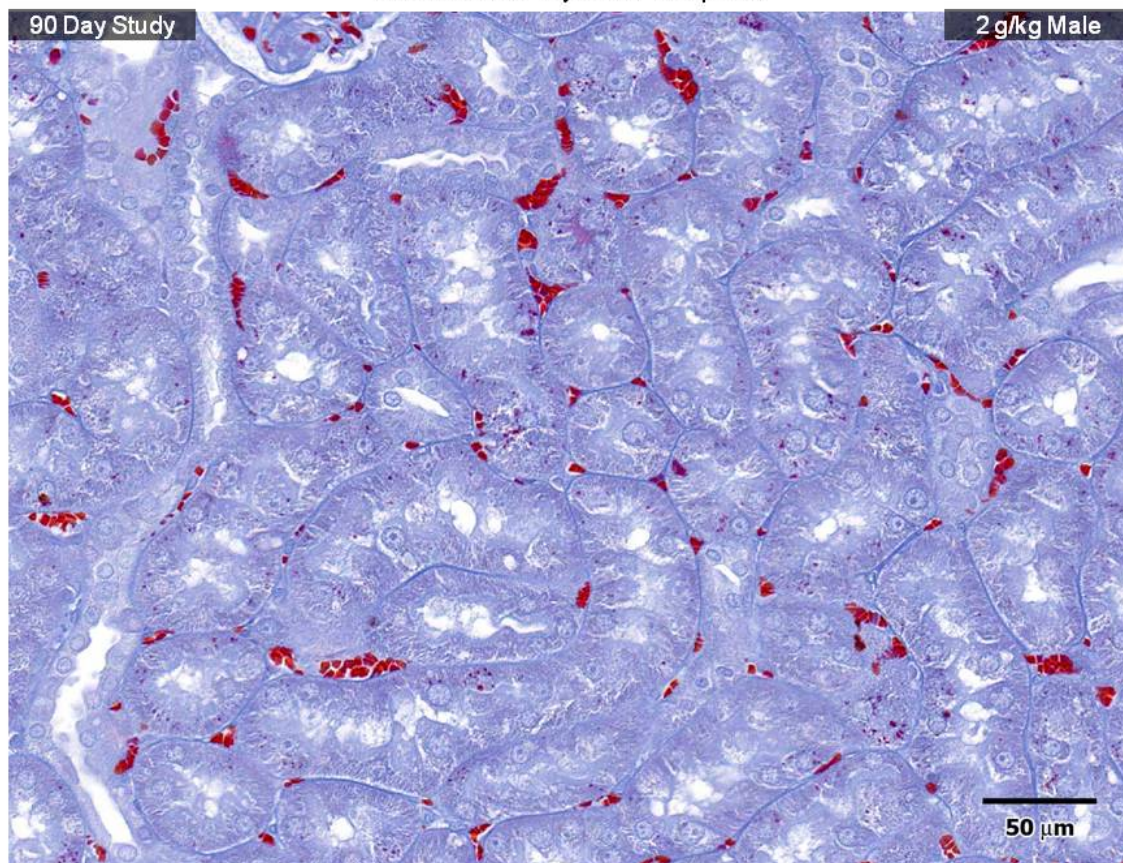

Granular Cast at OSOM/ISOM Junction



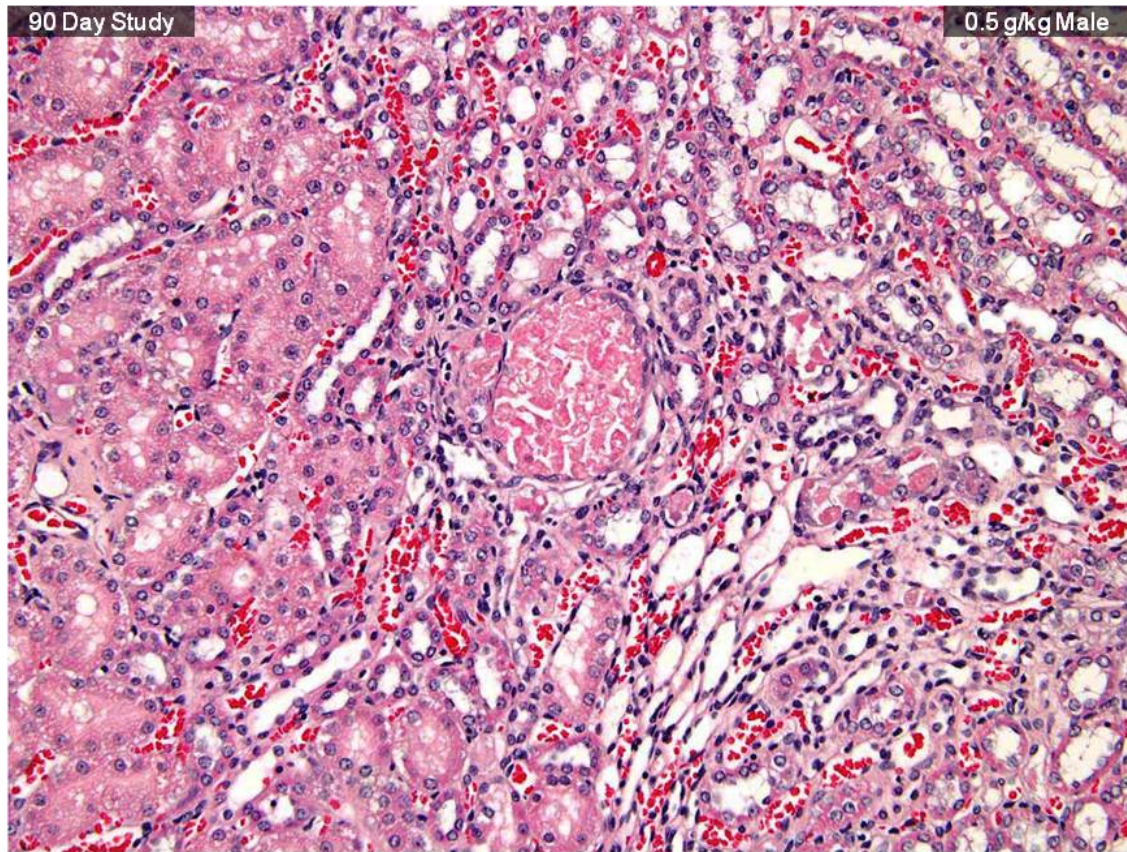

Linear Papillary Mineralization (HDA)



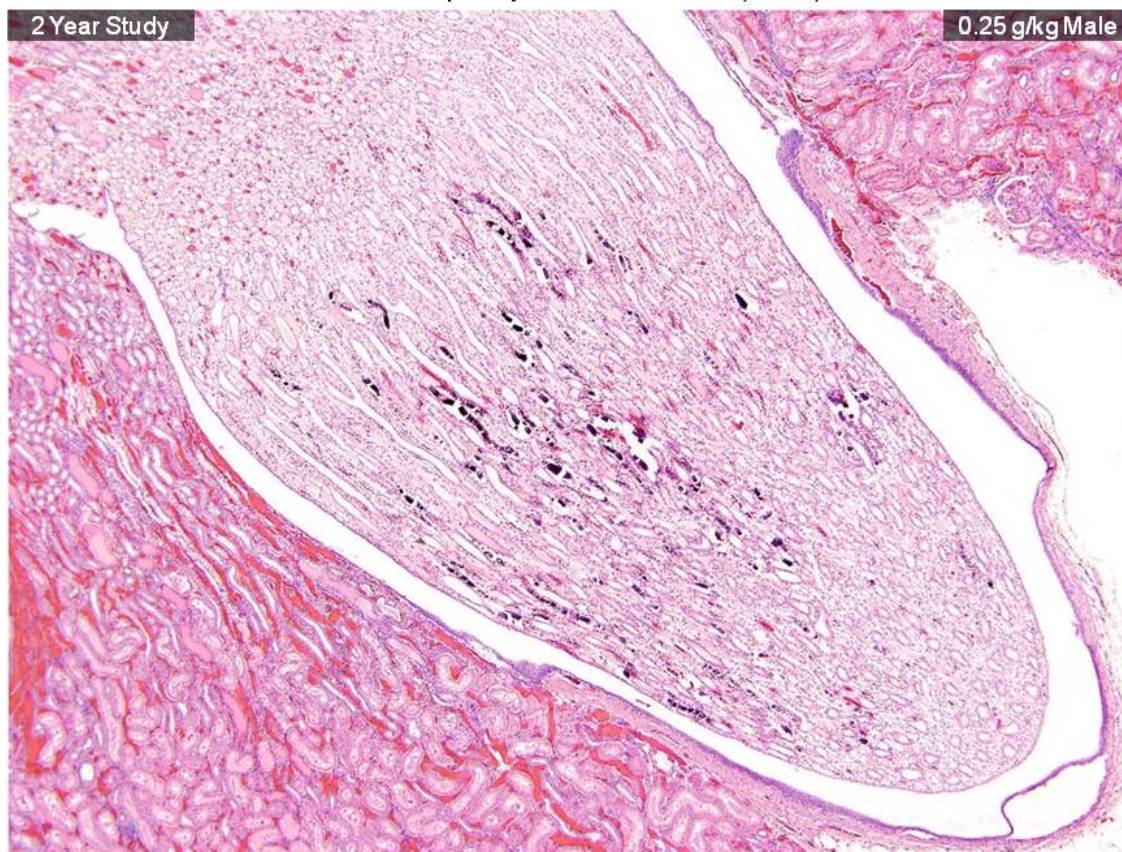

Linear Papillary Mineralization in Loops of Henle





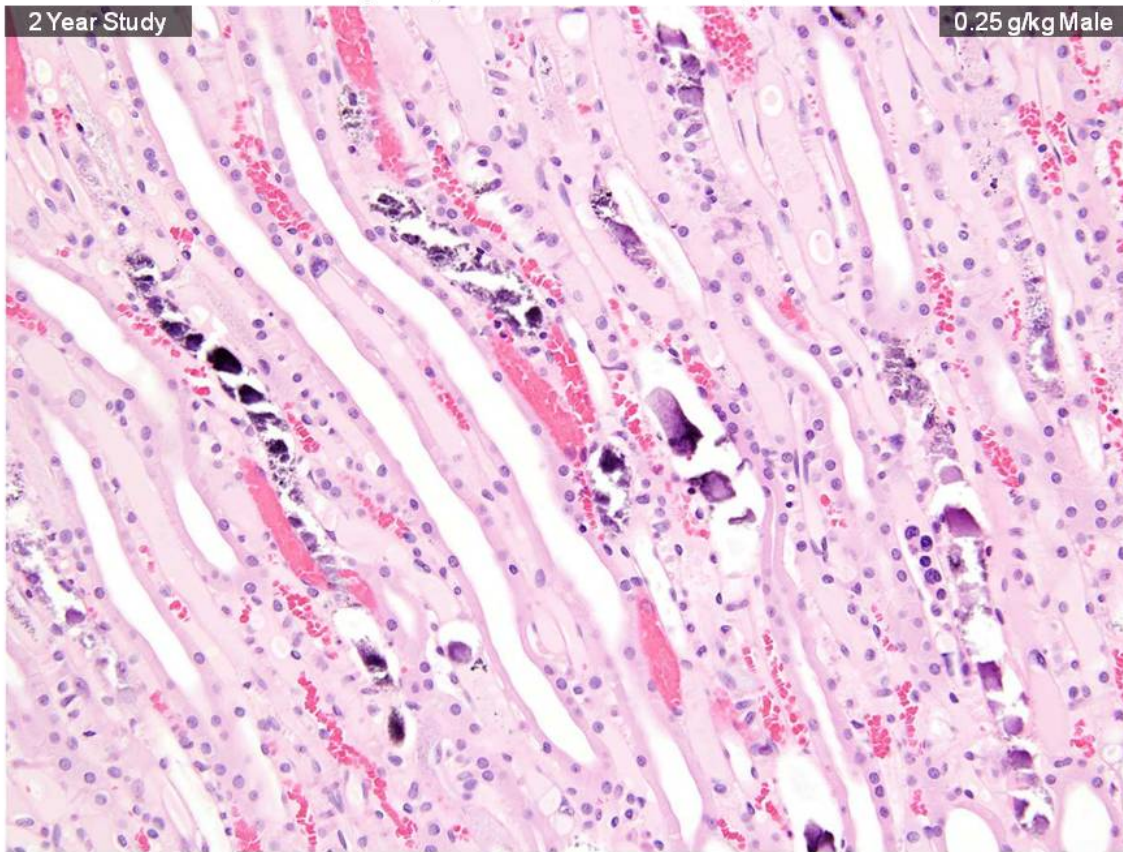



Summary

- There were complex degenerative tubular lesions in this study:

Nephrosis - not seen in previous NTP studies

Exacerbated CPN

HDA - decreased in higher doses





HDN

Hyaline Droplet Accumulation

Hyaline Droplet Pattern
Change

Tubular Hyperplasia

Granular Casts

Renal Tubular
Degeneration/Single Cell
Necrosis

Linear Papillary
Mineralization (2 Yr.)

CPN

BM Thickening

Hyaline Casts

Tubular Dilation

Tubular Hyperplasia

Tubular Atrophy

Chronic Inflammation

Interstitial Fibrosis

Single Cell Necrosis

Glomerular Changes

Nephrosis

Karyomegally

Collecting Duct Hyperplasia

Tubular Dilation

Tubular Hyperplasia

Tubular Atrophy

Chronic Inflammation

Interstitial Fibrosis

Single Cell Necrosis

Glomerular Changes?

Renal Tubule Hyperplasia

